# Dog Intestinal Anatomy



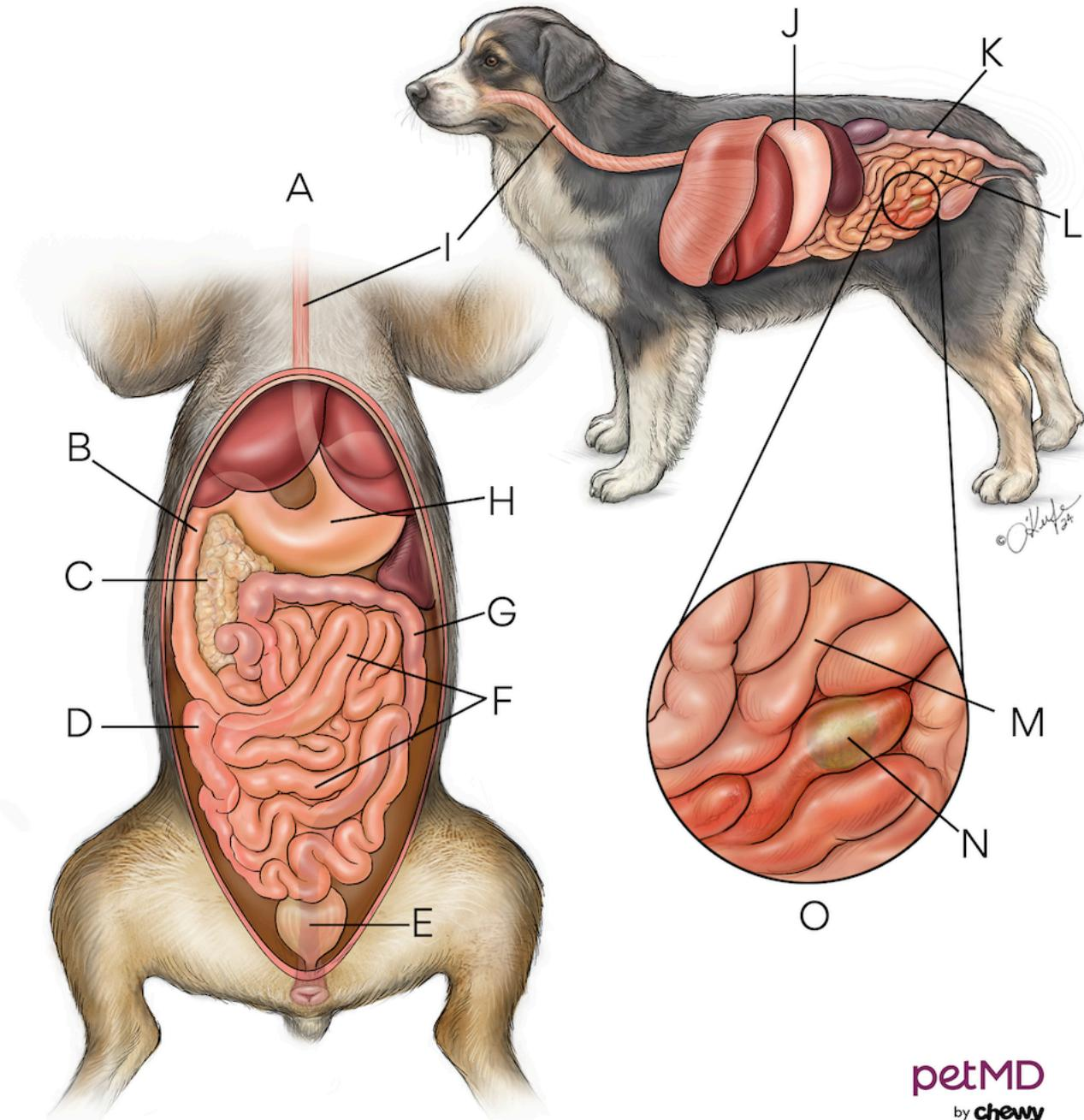

**petMD**  
by **chewy**

- |                           |                                   |                               |                           |
|---------------------------|-----------------------------------|-------------------------------|---------------------------|
| <b>A.</b> Normal anatomy  | <b>B.</b> Duodenum                | <b>C.</b> Pancreas            | <b>D.</b> Ileum           |
| <b>E.</b> Rectum          | <b>F.</b> Jejunum                 | <b>G.</b> Colon               | <b>H.</b> Stomach         |
| <b>J.</b> Stomach         | <b>K.</b> Large intestine (colon) | <b>I.</b> Esophagus           | <b>L.</b> Small Intestine |
| <b>M.</b> Small intestine | <b>N.</b> Foreign body            | <b>O.</b> Intestinal blockage |                           |